Avon Office

We are located just southeast of U.S. 36 and Dan Jones Road in Avon, only seven miles west of I-465.



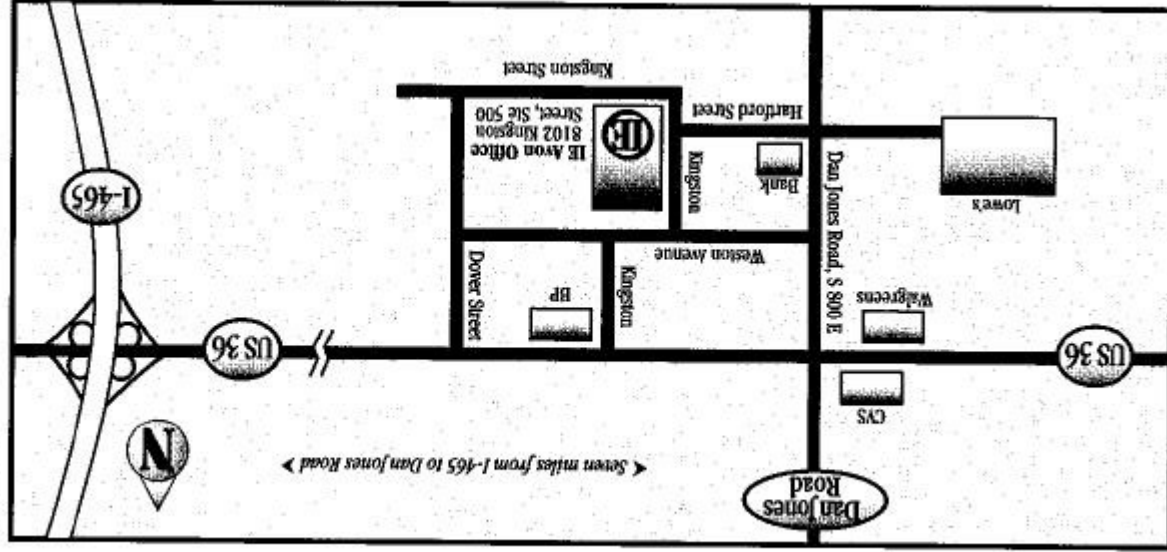

Indianapolis Office

We are located in the Triple A (AAA) building on the corner of 38th Street and Guion Road, just north of Westview Hospital.



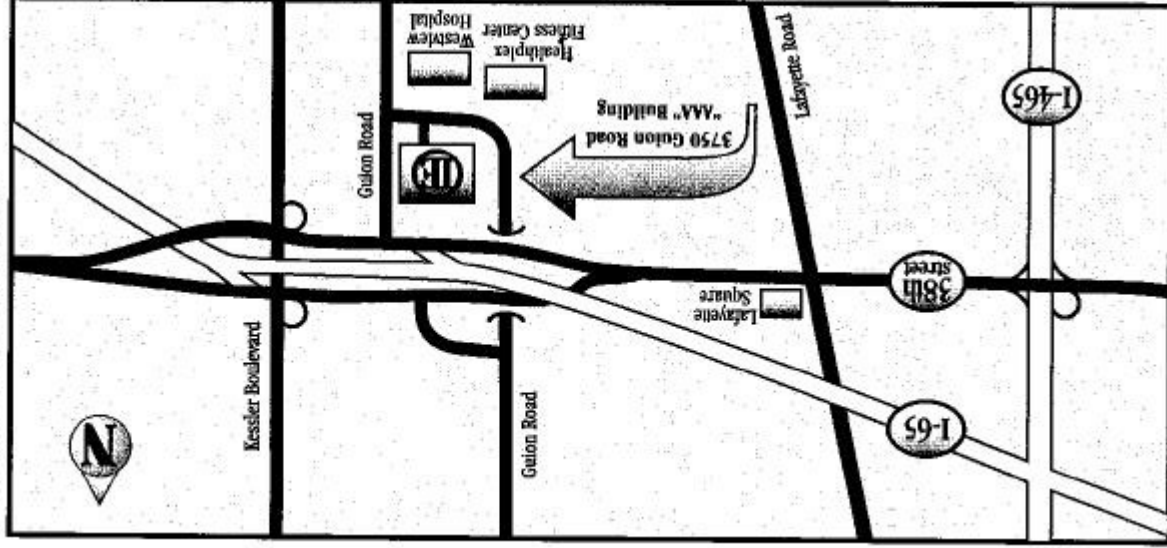

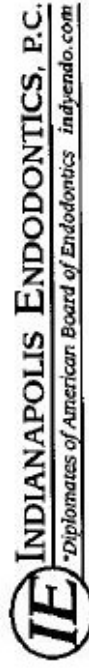

INDIANAPOLIS ENDODONTICS, P.C.

Diplomates of American Board of Endodontics indyendo.com

William R. Adams*, D.D.S., M.S.D. • Kenneth J. Spolnik*, D.D.S., M.S.D.
 Carl W. Newton*, D.D.S., M.S.D. • Kevin A. Deardorf, D.D.S., M.S.D.
 David H. Plotenhauer, D.D.S., M.S.D. • Benjamin H. Adams, D.D.S., M.S.D.
 Paul J. Ley, D.D.S., M.S.D.

☐ Indianapolis Office

3750 Guion Road, Suite 280
 Indianapolis, Indiana 46222
 (317) 924-3228
 Fax (317) 924-3737

☐ Avon Office

8102 Kingston Street, Suite 500
 Avon, Indiana 46123
 (317) 396-1873
 Fax (317) 279-2979

Practice Limited to Endodontics

Introducing _____

20 _____

Referred by Dr. _____

Prepare Post Space ☐ Yes ☐ No

Filling ☐ Yes ☐ No

Electrosurg ☐ Yes ☐ No

Band ☐ Yes ☐ No

MOLARS BICUS ANTERIORES BICUS MOLARS
 PDS PDS PDS PDS

Right	1	2	3	4	5	6	7	8	9	10	11	12	13	14	15	16	Upper
	32	31	30	29	28	27	26	25	24	23	22	21	20	19	18	17	Lower
																	Left

(CIRCLE TEETH FOR ENDODONTIC CONSIDERATION)

TO BE FILLED IN BY DENTIST

☐ Endodontics necessary for proper restoration.

☐ Pulp was exposed and was vital.

☐ Pulp was exposed and pulp was nonvital.

☐ Pulp was exposed and status of pulp couldn't be determined absolutely.

☐ Tooth is opened for drainage.

☐ X-ray revealed pulpal involvement.

☐ X-ray revealed radiolucency.

☐ Patient has vague toothache; please evaluate.

☐ Patient has pain, swelling or sensitivity; please evaluate.

☐ Other _____